J GIRON – P FAJADET

F, 50 ans

AVP, ceinture, Urgences ...



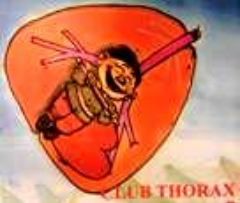

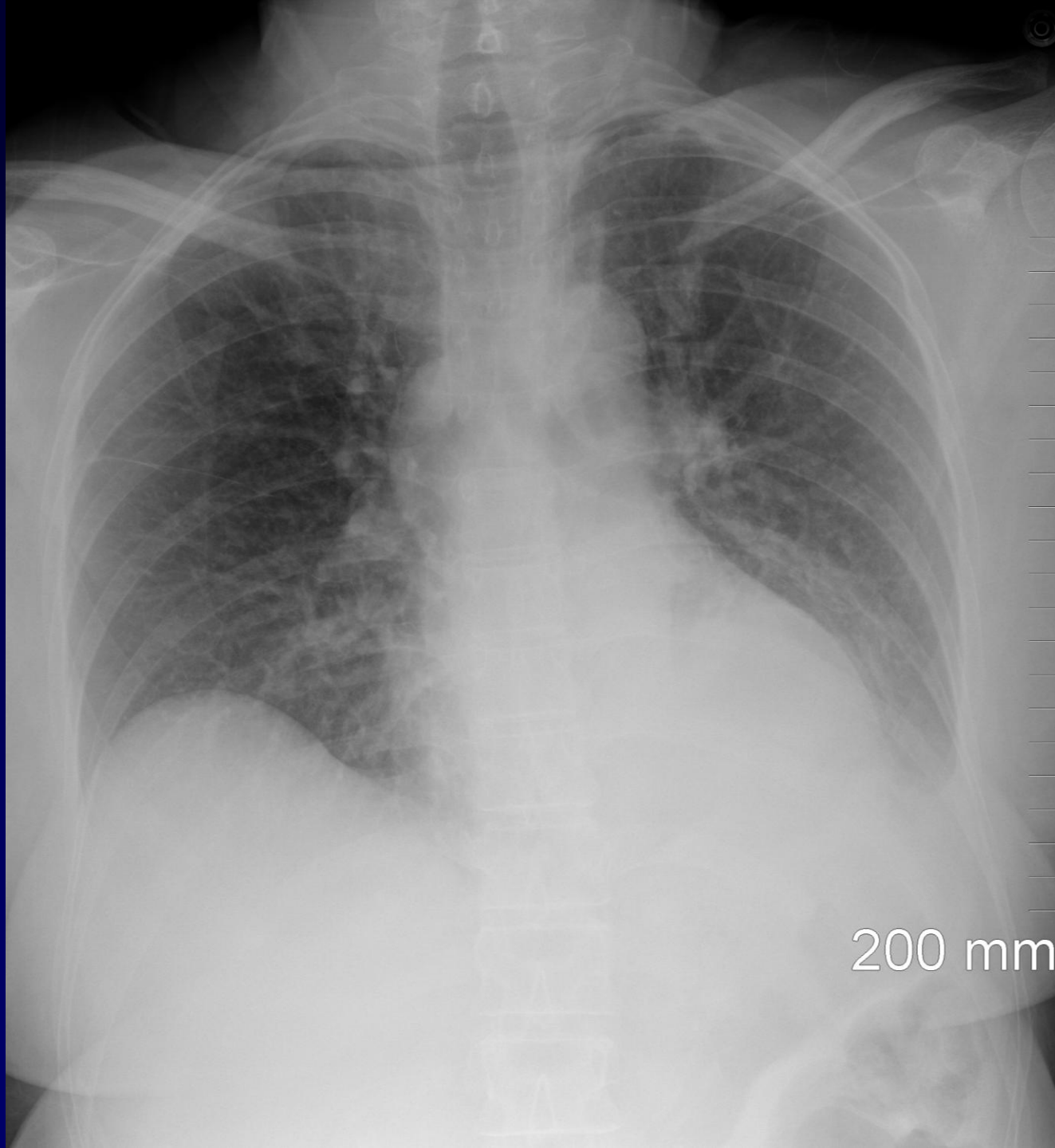

200 mm









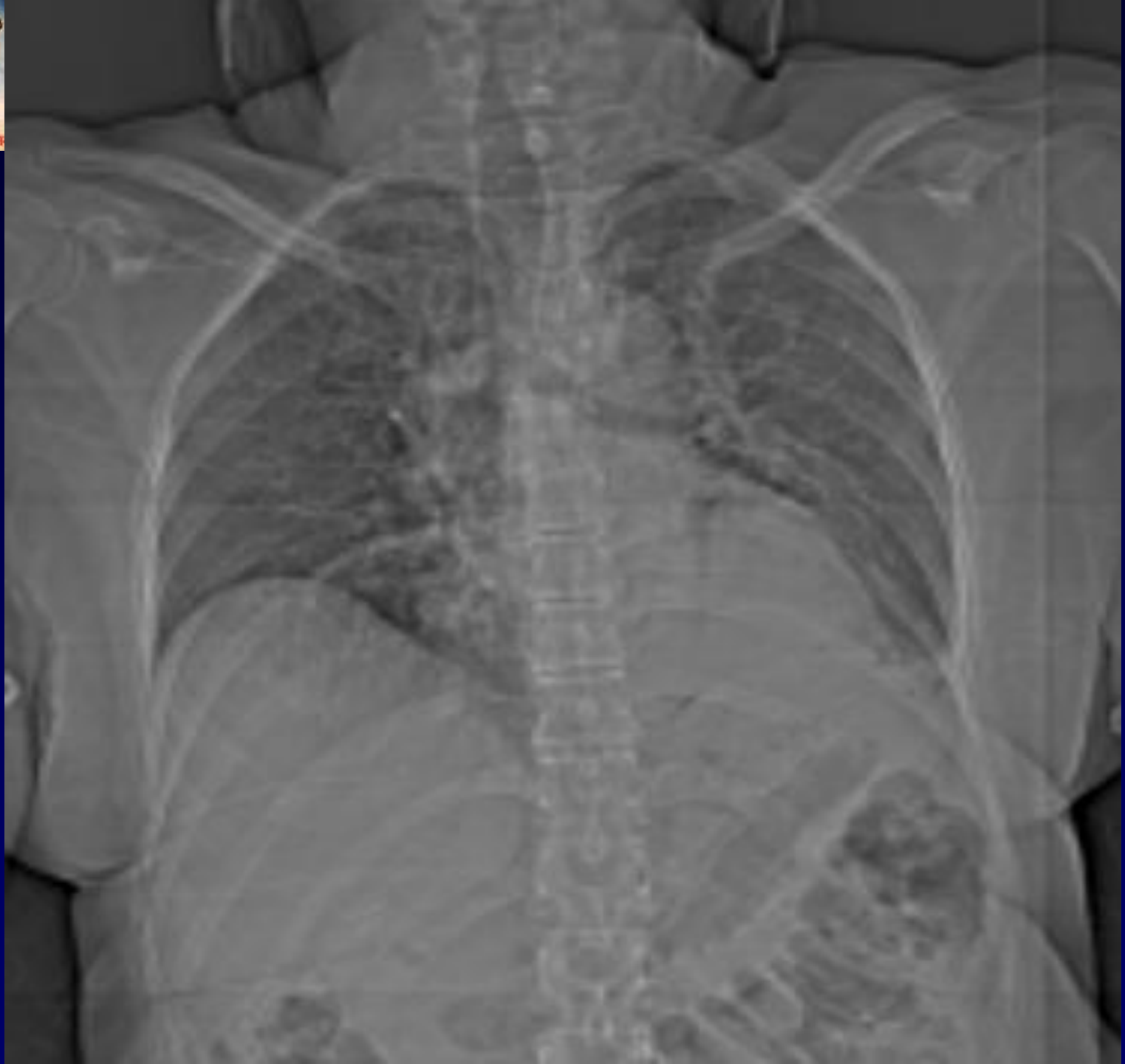

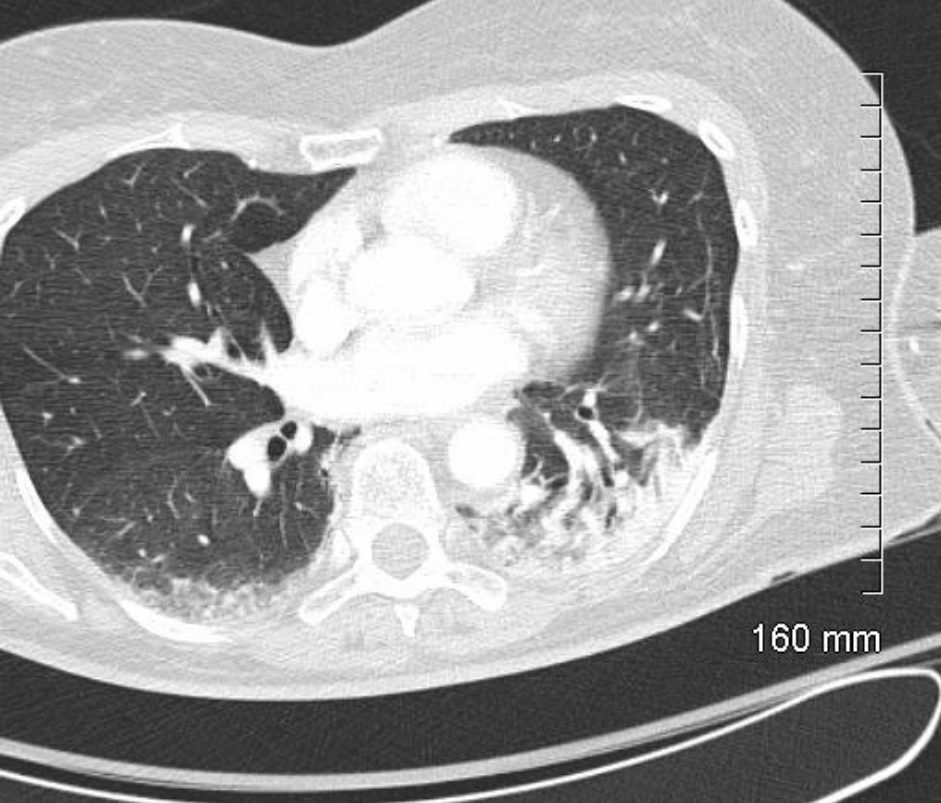

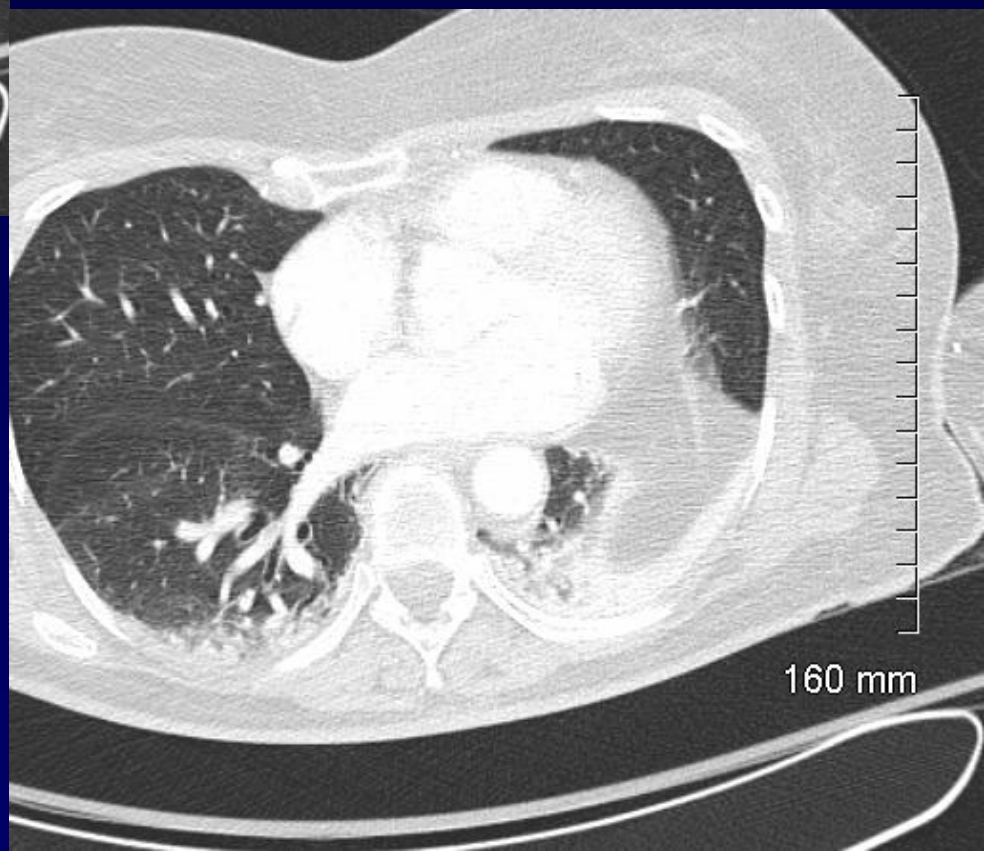

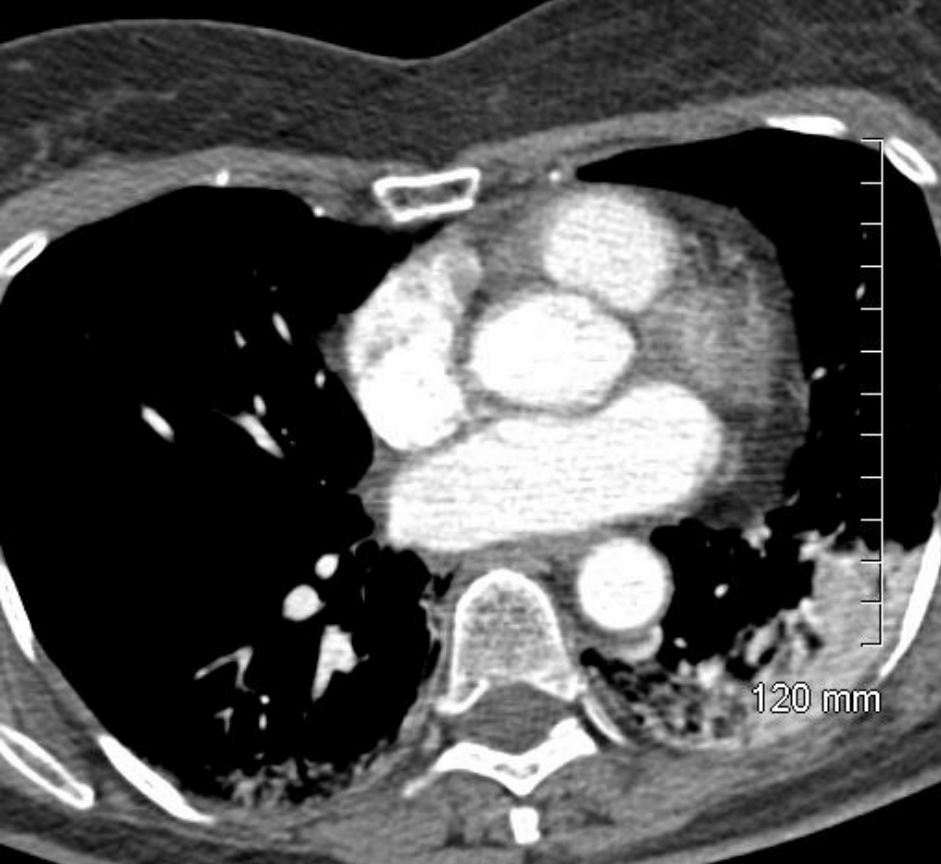

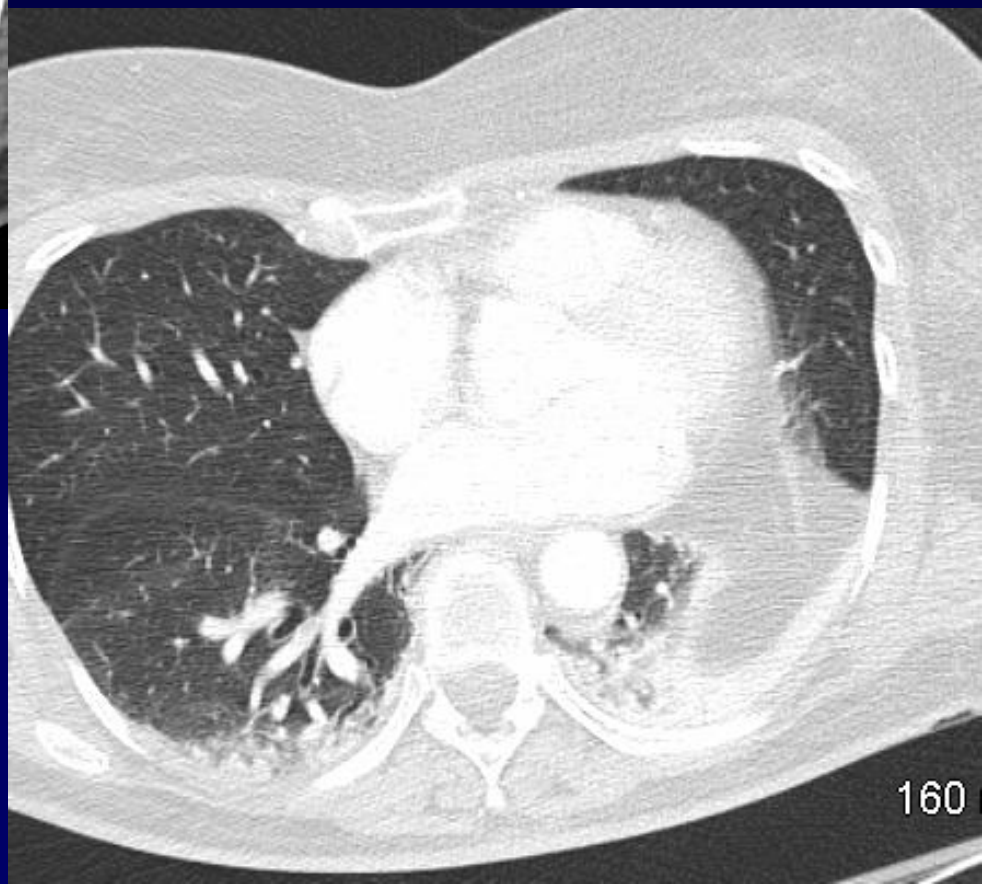

DIAGNOSTIC ?



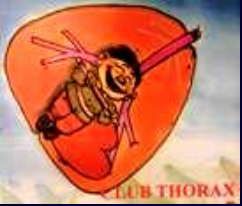

DIAGNOSTIC proposé aux Urgences:

**Hernie Traumatique du Diaphragme
Chirurgie**

...en urgence nocturne !

CONSTAT Chirurgical NEGATIF +++



MPR ... réalisé le lendemain!







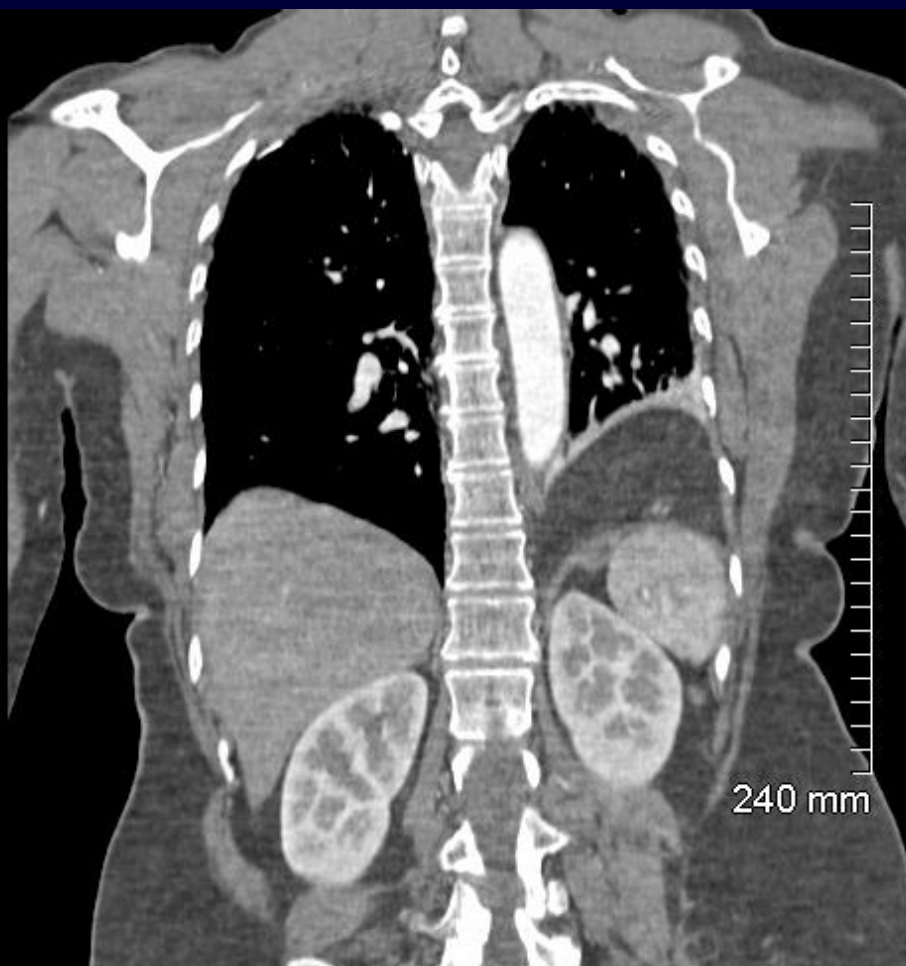

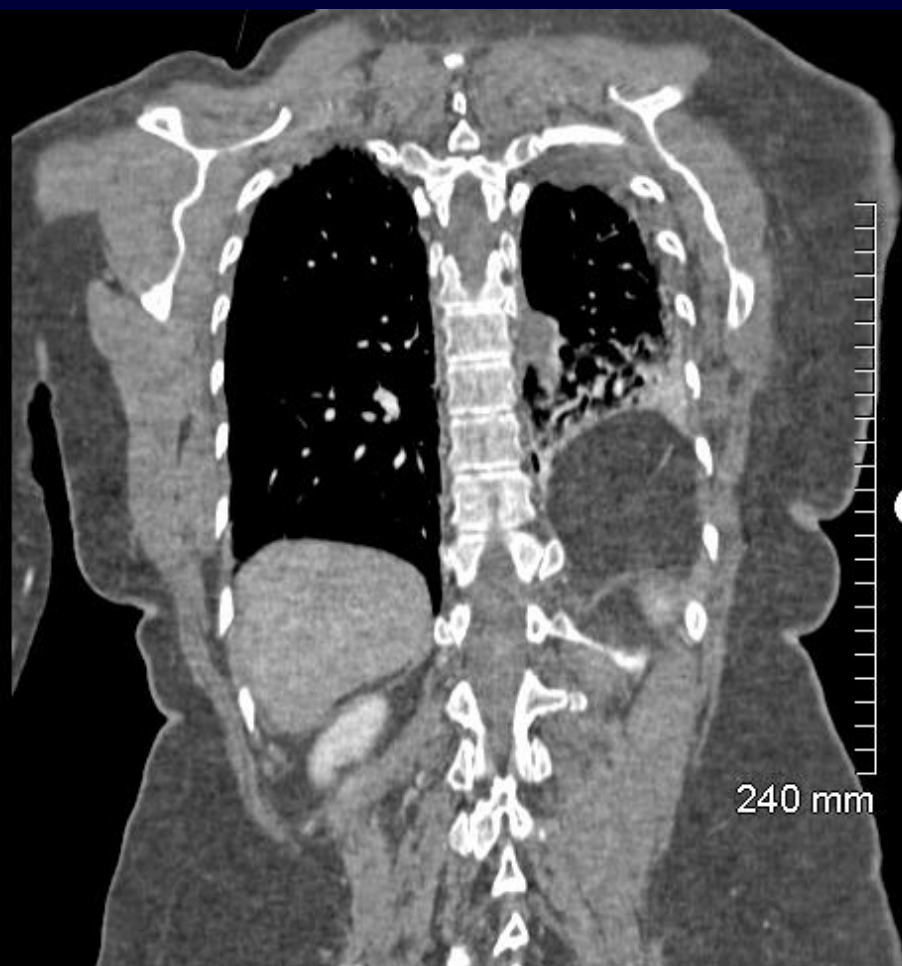

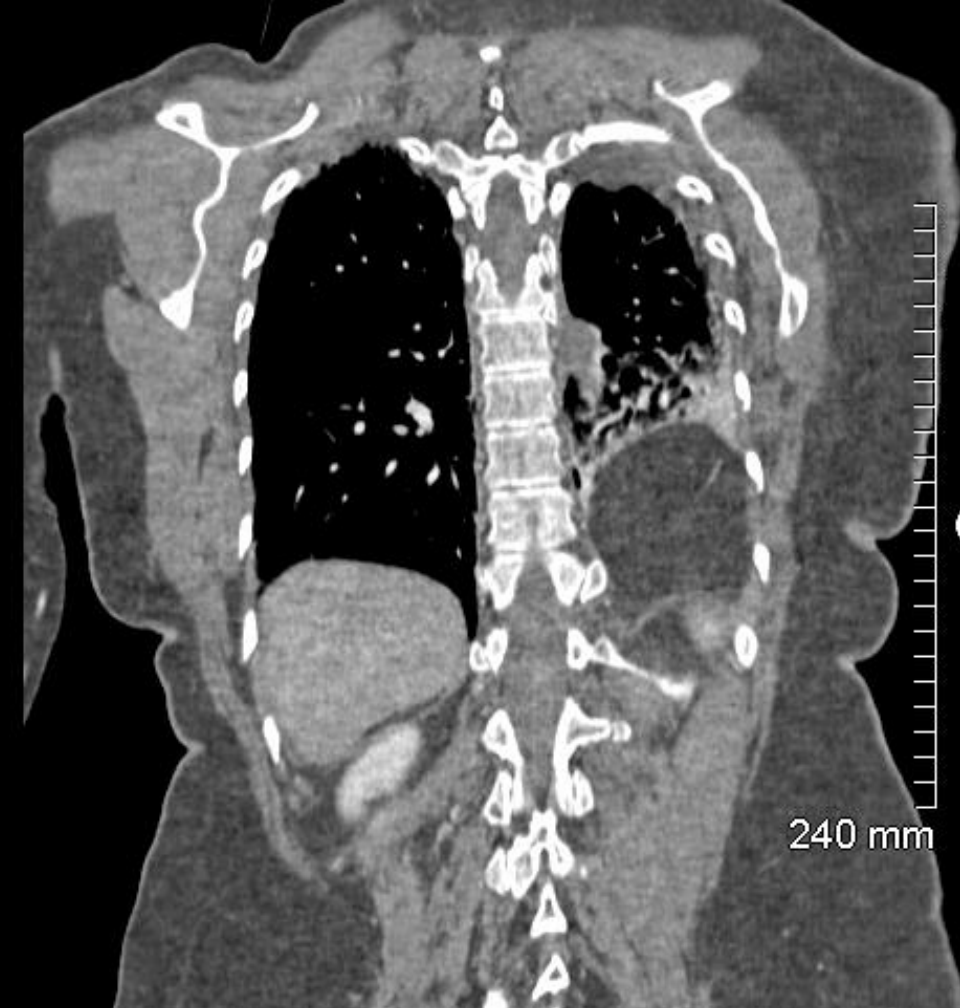

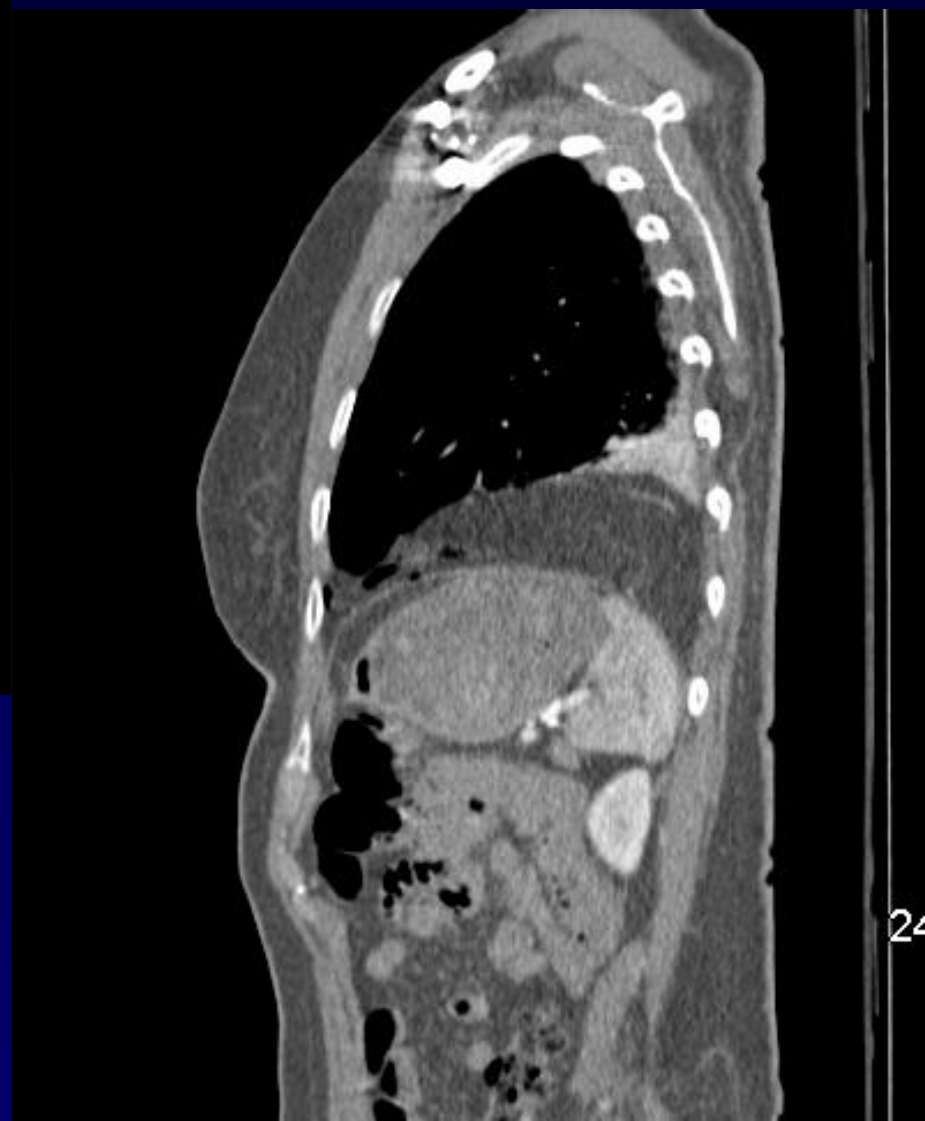

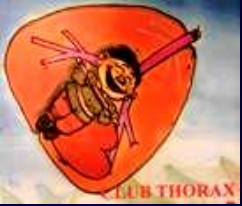

DIAGNOSTIC :

Erreur grave...

dans ambiance Trauma... certes !

...rate enlevée ...qui pouvait être gardée ..

« Lipome » sous pulmonaire

et Médiastinal

origine graisse périocardique (cf vascul)

...que faut –il en faire ?...Rien ?

Liposarcome ???